cle from the perichondrium on the posterior surface of costal cartilages.^{9,10}

Another problem in case of maxillectomy is the restoration of the maxillary alveolar arch. While the palate can be restored satisfactorily with soft tissue only, the cartilage and rib are inadequate as graft material when osseous-integrated implants are programmed, so this technique is unable to restore masticatory function. In our case, we performed a partial maxillectomy from the left canine area. The palate and maxillary alveolar arch defect was restored with soft tissue. One case report is too small to be significant, but this technique should be highly considered because it offers improvement and innovation in the immediate reconstructive surgery after head and neck cancer resection.

References

1. Harii K: Inferior rectus abdominis flaps, *in* Baker SR (ed): Microsurgical Reconstruction of the Head and Neck. New York, NY, Churchill Livingstone, 1989, pp 191-210

- Yamamoto Y, Sugihara T, Kuwahara H, et al: An anatomic study for the rectus abdominis myocutaneous flap combined with a vascularized rib. Plast Reconstr Surg 96:1336, 1995
- Yamamoto Y, Minakawa A, Kokubu I, et al: The rectus abdominis myocutaneous flap combined with vascularized costal cartilages in reconstructive craniofacial surgery. Plast Reconstr Surg 100:439, 1997
- 4. Boyd JB, Taylor GI, Corlett R, et al: The vascular territories of the superior epigastric and the deep inferior epigastric systems. Plast Reconstr Surg 73:1, 1984
- Nakayama B, Matsuura H, Hasegawa Y, et al: New reconstruction for total maxillectomy defect with a fibula osteocutaneous free flap. Br J Plast Surg 47:247, 1994
- Maruyama Y, Urita Y: Rib-latissimus dorsi osteomyocutaneous flap in reconstruction of a mandibular defect. Br J Plast Surg 38:234, 1985
- Nakatsuka T, Harii K, Yamada A, et al: Versatility of a free inferior rectus abdominis flap for head and neck reconstruction: Analysis of 200 cases. Plast Reconstr Surg 93:762, 1994
- Richard MA, Poole MD. The serratus anterior/rib composite flap in mandibular reconstruction. Br J Plast Surg 38:466, 1985
- Kyutoku S, Tsuji H, Inoue T, et al: Experience with the rectus abdominis myocutaneous flap with vascularized hard tissue for immediate orbitofacial reconstruction. Plast Reconstr Surg 103:395, 1999
- Jones NF, et al: Free rectus abdominis muscle flap reconstruction of the middle and posterior cranial base. Plast Reconstr Surg 78:471, 1986

J Oral Maxillofac Surg 63:1029-1032, 2005

Traumatic Prolapse of the Buccal Fat Pad (Traumatic Pseudolipoma): A Case Report and Literature Review

Todd G. Carter, DMD* and Mark Egbert, DDS⁺

Intraoral herniation of the buccal fat pad is a rarely encountered injury among the very young. It frequently presents as an expanding pedunculated mass of soft tissue emanating from the buccal mucosa following a minor trauma to the buccal soft tissues. The purpose of this article is to report a case of traumatic

© 2005 American Association of Oral and Maxillofacial Surgeons 0278-2391/05/6307-0024\$30.00/0 doi:10.1016/j.joms.2005.03.019 prolapse of the buccal fat pad in a young girl, and to review the English literature with respect to this unusual injury.

Report of a Case

A 25-month-old African-American girl presented to the emergency room late in the evening with concern for a large and expanding intraoral lesion. Her mother reported that the child had been playing in another room when she was suspected to have fallen and was found to have some oral bleeding as well as an intraoral swelling. No definite traumatic event was witnessed. The mother reports the swelling is rapidly increasing in size. She was noted to have a large, smooth mass in the right oral cavity which was reddish in color (Fig 1). The mass was noted to be continuing to enlarge during the examination. It was thought to be a pedunculated lesion from the buccal mucosa or alveolus, but because of the child's uncooperativeness, a detailed examination was not possible. Past medical and surgical histories were unremarkable. Her mother reported providing daily oral care and denied the presence of any lesion before this event. Laboratory investigation was essentially

^{*}Formerly, Chief Resident, Oral and Maxillofacial Surgery, Department of Oral and Maxillofacial Surgery, University of Washington, Seattle, WA; currently, Private Practice, Wailuku, HI.

[†]Chief, Division of Pediatric Oral and Maxillofacial Surgery, Children's Hospital and Regional Medical Center, Seattle, WA and Associate Professor, Oral and Maxillofacial Surgery, University of Washington, Seattle, WA.

Address correspondence and reprint requests to Dr Egbert: 4575 Sand Point Way NE, Seattle, WA 98105; e-mail: Egbert@u.washington. edu

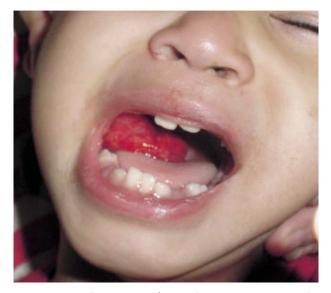

FIGURE 1. Initial appearance of intraoral mass on presentation to the emergency department.

Carter and Egbert. Traumatic Prolapse of the Buccal Fat Pad. J Oral Maxillofac Surg 2005.

normal. The patient was admitted to have an exam under anesthesia, and appropriate surgical intervention, the following morning.

The following morning the lesion had not significantly enlarged, but had become deeper blue in color (Fig 2). In the operating room, she was noted to have an approximately 3×1.5 -cm pedunculated mass arising from the right buccal mucosa approximately 1 cm posteroinferior to the orifice of the Stenson's duct (Fig 3). The right parotid duct expressed clear saliva without any difficulty. The defect was extended approximately 0.5 cm and the lesion was dissected deeply along the stalk. The lesion was subsequently excised and submitted for histopatho-

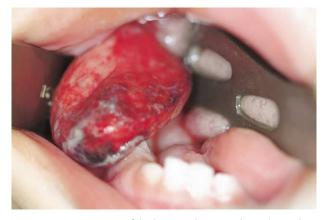

FIGURE 3. Examination of the lesion under general anesthesia demonstrating a pedunculated mass originating in the buccal mucosa at the level of the occlusal plane through a small defect in the buccal soft tissues.

Carter and Egbert. Traumatic Prolapse of the Buccal Fat Pad. J Oral Maxillofac Surg 2005.

logic examination (Figs 4 and 5). The laceration was irrigated and closed in simple fashion with resorbable sutures. Pathologic exam demonstrated fat consistent with the buccal fat pad.

Discussion

Traumatic herniation of the buccal fat pad into the oral cavity was first reported in the English literature by Clawson et al¹ in 1968. Shortly thereafter, Brooke et al reported another case of intraoral prolapse of the buccal fat pad and coined the term *traumatic pseudo-lipoma*.² A review of the English literature indicates this is an extremely rare injury, with this case being one of only 19 ever reported (Table 1).¹⁻¹⁵ Analysis of

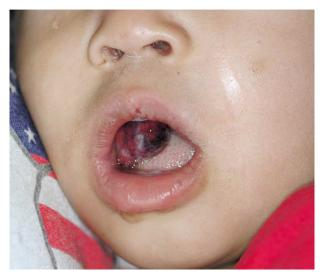

FIGURE 2. Appearance of the lesion the following morning reflecting the changes associated with thrombosis and focal necrosis.

Carter and Egbert. Traumatic Prolapse of the Buccal Fat Pad. J Oral Maxillofac Surg 2005.

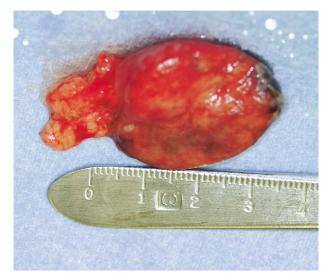

FIGURE 4. Excised specimen.

Carter and Egbert. Traumatic Prolapse of the Buccal Fat Pad. J Oral Maxillofac Surg 2005.

Author	Year	Age/Gender	Mechanism of Injury	Treatmen
Clawson ¹	1968	24 mo/F	Fall on broom handle	Replaced
Brooke ²	1969	28 mo/M	Face vs chair	Excision
Browne ³	1970	10 mo/M	Model antelope horn	Replaced
Cavina ⁴	1972	5 mo/M	Spoon	Excision
Messenger ⁵	1977	48 mo/M	Fall of scooter	Excision
Wolford ⁶	1981	8 mo/F	Тоу	Excision
Judah ⁷	1984	4 mo/M	Unknown	Excision
Peacock ⁸	1985	10 mo/M	Pencil	Excision
Fleming ⁹	1986	10 mo/M	Edge of fireguard	Excision
		144 mo/M	Fist vs face	Replaced
Kellner ¹⁰	1987	18 mo/M	Comb	Excision
Haria ¹¹	1991	48 mo/M	Fall from bicycle	Excision
Takenoshita ¹²	1995	20 mo/F	Toothbrush	Excision
Zipfel ¹³	1996	9 mo/F	Hairbrush	Excision
		21 mo/M	Face vs table	Excision
Horie ¹⁴	2001	10 mo/M	Chopstick	Replaced
		21 mo/F	Toothbrush	Excision
Patil ¹⁵	2003	48 mo/F	Fall	Excision
Carter	2005	25 mo/F	Unknown	Excision

Table 1. SUMMARY OF THE ENGLISH LITERATURE REPORTS OF TRAUMATIC PSEUDOLIPOMA

Carter and Egbert. Traumatic Prolapse of the Buccal Fat Pad. J Oral Maxillofac Surg 2005.

the data indicates this event typically occurs in children ranging from 4 months to 4 years; however, 1 case has been reported in a 12-year-old boy.⁹ Additionally, Marano et al¹⁶ reported a case of traumatic herniation in a 21-year-old man with a zygomaticomaxillary complex fracture; however, this herniation was into the maxillary sinus and not the oral cavity as in all the other reported instances. Median age of reported cases is 20 months.

The buccal fat pad was first described by Heister¹⁷ in 1732; however, he believed it to be a glandular structure, and named it the "glandular morlares." The true fatty nature of the tissue was defined by Bichat¹⁸

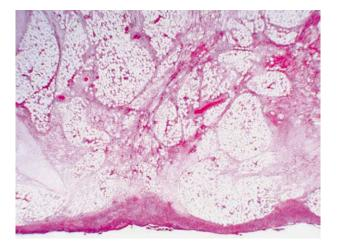

FIGURE 5. Histopathologic section of the lesion demonstrating groups of adipocytes in a connective tissue stroma along with inflammatory infiltrate.

Carter and Egbert. Traumatic Prolapse of the Buccal Fat Pad. J Oral Maxillofac Surg 2005.

in 1802, and became known as the "buccal fat pad of Bichat," or the "corpus adeposum buccae." Stuzin¹⁹ describes the fat pad as a rounded, biconvex structure with a thin but distinctive capsule lying between the buccinator and masseter muscles. It consists of a main body with 4 main extensions: buccal, pterygoid, superficial, and deep temporal. The buccal fat pad is located within the masticatory space and is in intimate association with the muscles of mastication, the parotid duct, and the facial nerve. It serves as a lining of the masticator space and is believed to aid in facilitating muscular movement. While it has been referred to as a surgical nuisance with many procedures in oral and maxillofacial surgery, it does have some valuable surgical functions. It can serve as a well vascularized, and readily obtainable, local flap in oral reconstructive procedures. It also may be removed in the buccal lipectomy procedure for cosmetic purposes. The buccal fat pad has increased volume in neonates and infants and has been referred to as the "suctorial pad." This suckling activity in infants and young children may actually promote herniation following an injury to the buccal tissues.

Traumatic herniation of the buccal fat pad usually presents immediately, or within several hours of the initial injury. Typical inciting injuries are falls with a sharp object in the mouth, or a fall resulting in a laceration of the buccal tissues from occlusal trauma. It is soft, nontender, nonpulsatile, and does not blanch. It is pedunculated in nature and originates from the buccal mucosa near the parotid duct at the level of the maxillary occlusal plane. The mass is typically about 3 cm \times 1.5 cm \times 1.5 cm in dimension.

Initially it is yellow or red in color but progressively darkens to purple or deep blue as thrombosis and necrosis occurs. Often the observation of the intraoral mass is preceded by a minor, self-limited sentinel bleed. Only 1 case report describes any airway embarrassment; however, no details were provided, and no intervention occurred for another 24 hours without any apparent sequelae.⁸

Histologic examination reveals a connective tissue stroma with sheets and groups of adipocytes without atypia and no epithelial cover. The interstitial spaces are often occupied with extravasated red cells and acute or chronic inflammatory infiltrate. Focal thrombosis and necrosis have also been described.

Treatment consists of 1 of 2 surgical procedures, based mainly on the time from the initial injury. Replacing the tissue and closing the wound primarily has achieved good results. This is applicable to situations where an early diagnosis is made before inflammatory changes have occurred. In those situations where there is a delay before diagnosis or treatment, excision is preferred because of contamination and necrosis of the tissue. There is no longterm follow-up available as to the esthetic consequences of this method. With either method, care should be taken to avoid injury to the Stenson's duct and orifice.

References

 Clawson JR, Kline KK, Armbrecht EC: Trauma-induced avulsion of the buccal fat pad into the mouth: Report of case. J Oral Surg 26:546, 1968

- Brooke RI, MacGregor AJ: Traumatic pseudolipoma of the buccal mucosa. Oral Surg Oral Med Oral Pathol 28:223, 1969
- Browne WG: Herniation of buccal fat pad. Oral Surg Oral Med Oral Pathol 29:181, 1970
- 4. Cavina RA: Herniation of buccal fat pad. A case report. Br Dent J 132:272, 1972
- Messenger KL, Cloyd W: Traumatic herniation of the buccal fat pad. Report of a case. Oral Surg Oral Med Oral Pathol 43:41, 1977
- Wolford DG, Stapleford RG, Forte RA, et al: Traumatic herniation of the buccal fat pad: Report of case. J Am Dent Assoc 103:593, 1981
- 7. Judah MW, Bach DE: Buccal fat pad herniation in an infant. Gen Dent 32:300, 1984
- Peacock TR, Kessel IJ: Traumatic herniation of buccal pad of fat. Br Dent J 158:128, 1985
- 9. Fleming P: Traumatic herniation of buccal fat pad: A report of two cases. Br J Oral Maxillofac Surg 24:265, 1986
- Kellner MJ: Traumatic herniation of the buccal fat pad. Case report. J Can Dent Assoc 53:293, 1987
- Haria S, Kidner G, Shepard JP: Traumatic herniation of the buccal fat pad into the oral cavity. Int J Paediatr Dent 1:159, 1991
- 12. Takenoshita Y, Shimada M, Kubo S: Traumatic herniation of the buccal fat pad: Report of case. ASDC J Dent Child 62:201, 1995
- Zipfel TE, Street DF, Gibson WS, et al: Traumatic herniation of the buccal fat pad: A report of two cases and review of the literature. Int J Pediatr Otorhinolaryngol 38:175, 1996
- 14. Horie N, Shimoyama T, Kaneko T, et al: Traumatic herniation of the buccal fat pad. Pediatr Dent 23:249, 2001
- Patil R, Singh S, Subba Reddy VV: Herniation of the buccal fat pad into the oral cavity. A case report. J Indian Soc Pedod Prev Dent 21:152, 2003
- Marano PD, Smart EA, Kolodny SC: Traumatic herniation of buccal fat pad into maxillary sinus: Report of case. J Oral Surg 28:531, 1970
- 17. Heister L: Compendium Anatomicum, Norimbergae, 1732
- Bichat F: Anatomie generale, appliqué a la physilogie et a la medicine. Paris, Grosson, Gabon et cie, 1802
- Stuzin JM, Wagstrom L, Kawamoto HK, et al: The anatomy and clinical applications of the buccal fat pad. Plast Reconstr Surg 85:29, 1990